



PATIENT

Jade Codella

SPECIES

Feline

BREED

DSH

SEX

FS

AGE

11 y

WEIGHT

10.9 lb

PRESENTING CLINICAL SIGNS

Wheezing, increased respiratory effort, on and off open mouth breathing. Radiographs showed cardiomegaly. BNP normal.

ECHOCARDIOGRAPHIC FINDINGS

2D, M-mode, and Doppler study.

Left atrial size is normal. The mitral valve is normal. Left ventricular wall thickness is normal. Left ventricular internal dimensions are normal. Left ventricular systolic function is normal. The aorta and aortic valve are normal. Right atrial and right ventricular dimensions are normal. The tricuspid valve is normal. The pulmonary artery and pulmonic valve are normal. No shunting lesions are visualized. No heartworms are visualized. No pericardial effusion or cardiac masses are seen.

LA/Ao - 1.42
 IVSd - 5.0 mm
 LVPWd - 4.9 mm
 LVIDd - 18.3 mm
 LVIDs - 9.1 mm
 FS - 50.3%
 LVOT - 0.81 m/s
 RVOT - 0.59 m/s

INTERPRETED BY

Keith Blass, DVM, MS,
 DACVIM (Cardiology)

ASSESSMENT/RECOMMENDATIONS

Normal echocardiogram

This examination demonstrates no evidence of structural heart disease. As such, it appears unlikely that Jade's respiratory clinical signs are cardiogenic in origin.

No therapy is recommended based on this exam.

A recheck echocardiogram is recommended if new physical exam and/or clinical abnormalities suggestive of the presence of cardiac dysfunction develop.

IMAGING PERFORMED BY

Kerri Becker

HOSPITAL NAME

Wantage VH

REFERRING VET

Dr. Bullock

INVOICE

DATE

5/22/26





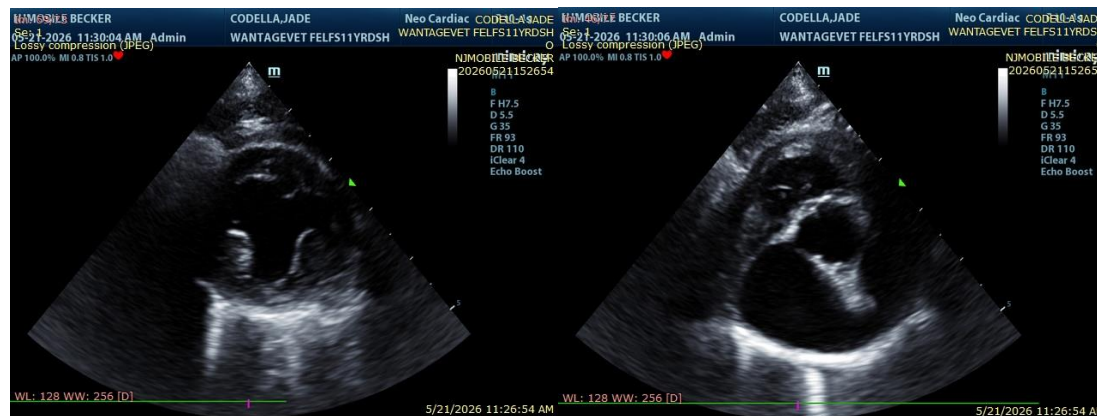

PATIENT

Jade Codella

SPECIES

Feline

BREED

DSH

SEX

FS

AGE

11 y

WEIGHT

10.9 lb

INTERPRETED BY

Keith Blass, DVM, MS,
DACVIM (Cardiology)

IMAGING PERFORMED BY

Kerri Becker

HOSPITAL NAME

Wantage VH

REFERRING VET

Dr. Bullock

INVOICE

DATE

5/22/26

The information and recommendations provided are based on the images presented by the referring veterinarian/sonographer. No evaluation can be communicated regarding pathology that was not visible in the image/video clips provided.

Thank you for this referral. If the clinical or image interpretation does not parallel your findings or if I can be of any further assistance please contact me.

Keith Blass, DVM, MS, DACVIM (Cardiology) info@SonoPath.com